

1/12

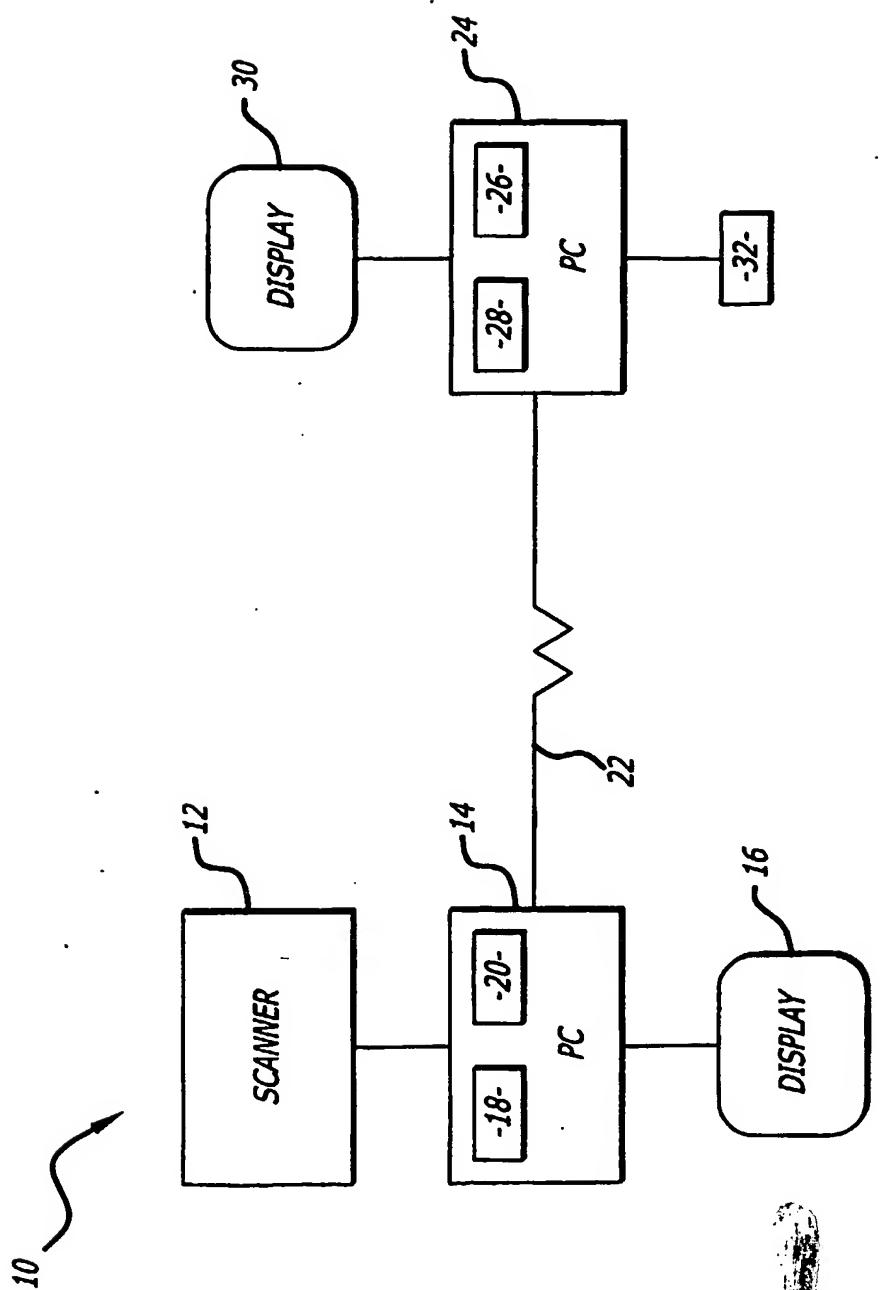

FIG. 1

2/12

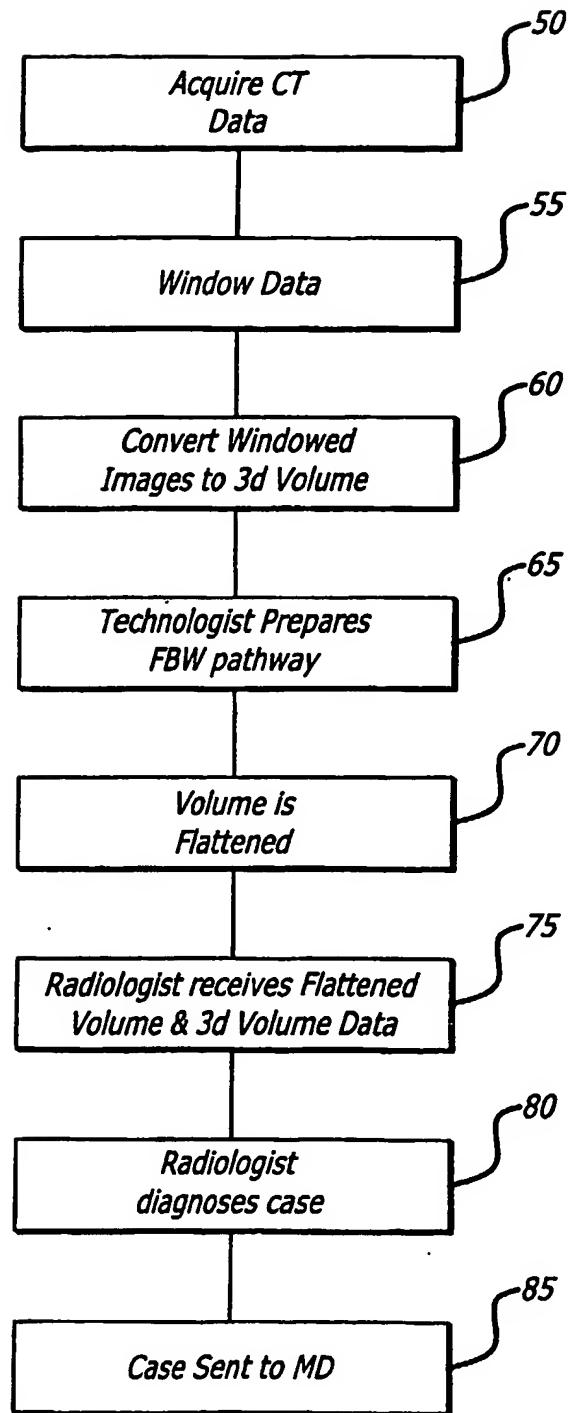

FIG. 2

10/507337

WO 03/077758

PCT/US03/07996

3/12

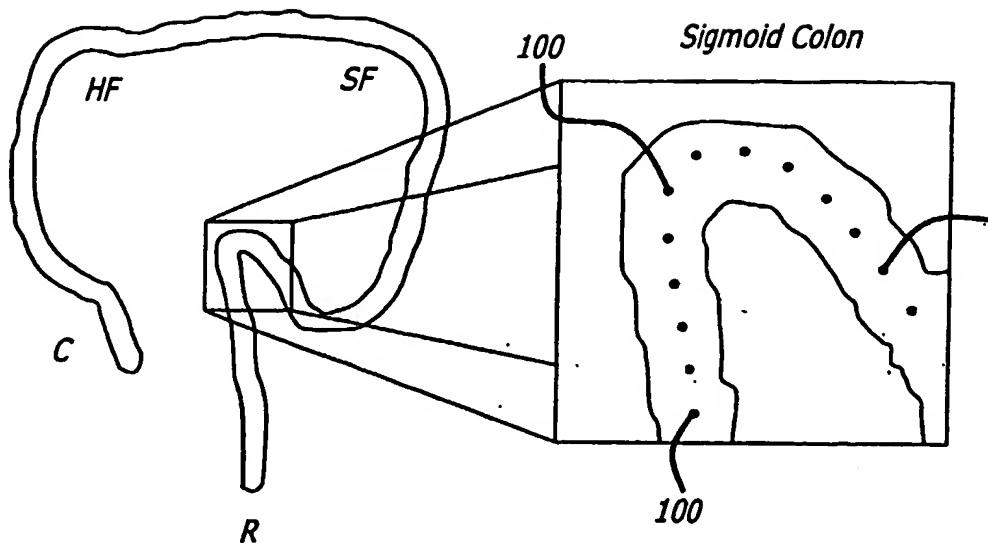

FIG. 3



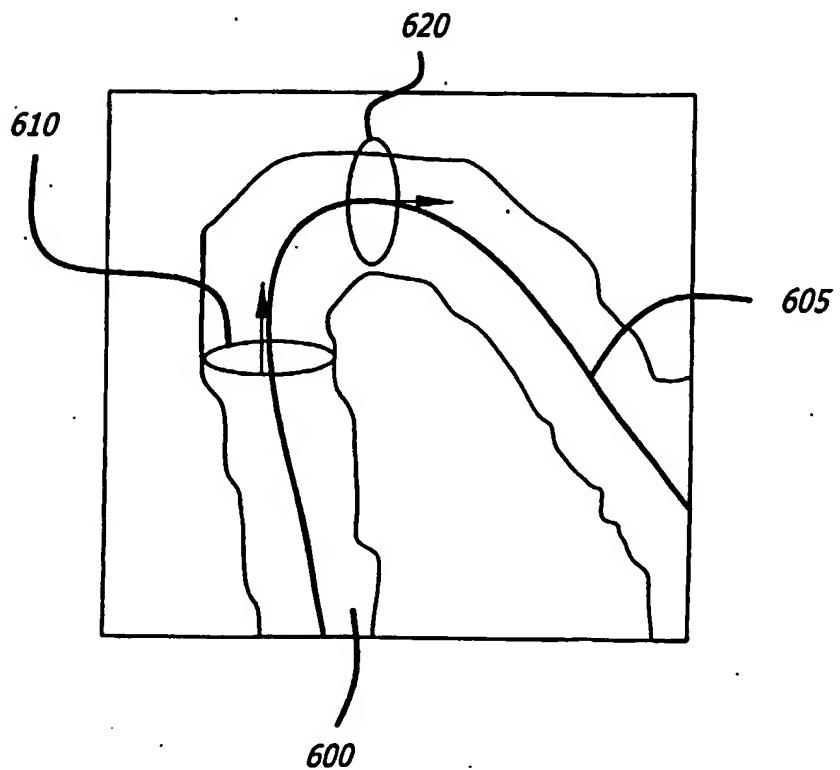

4/12

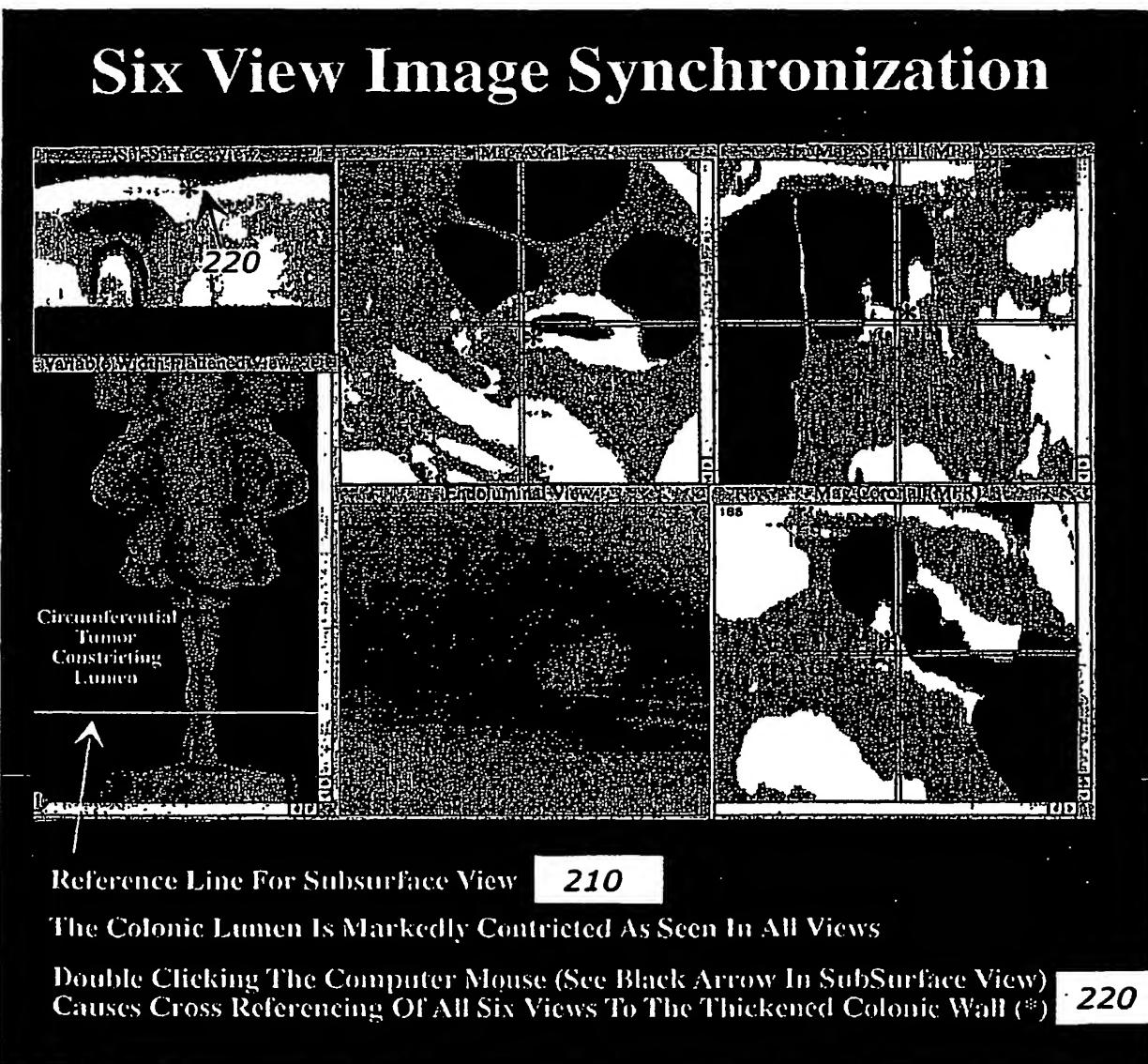

FIG. 4

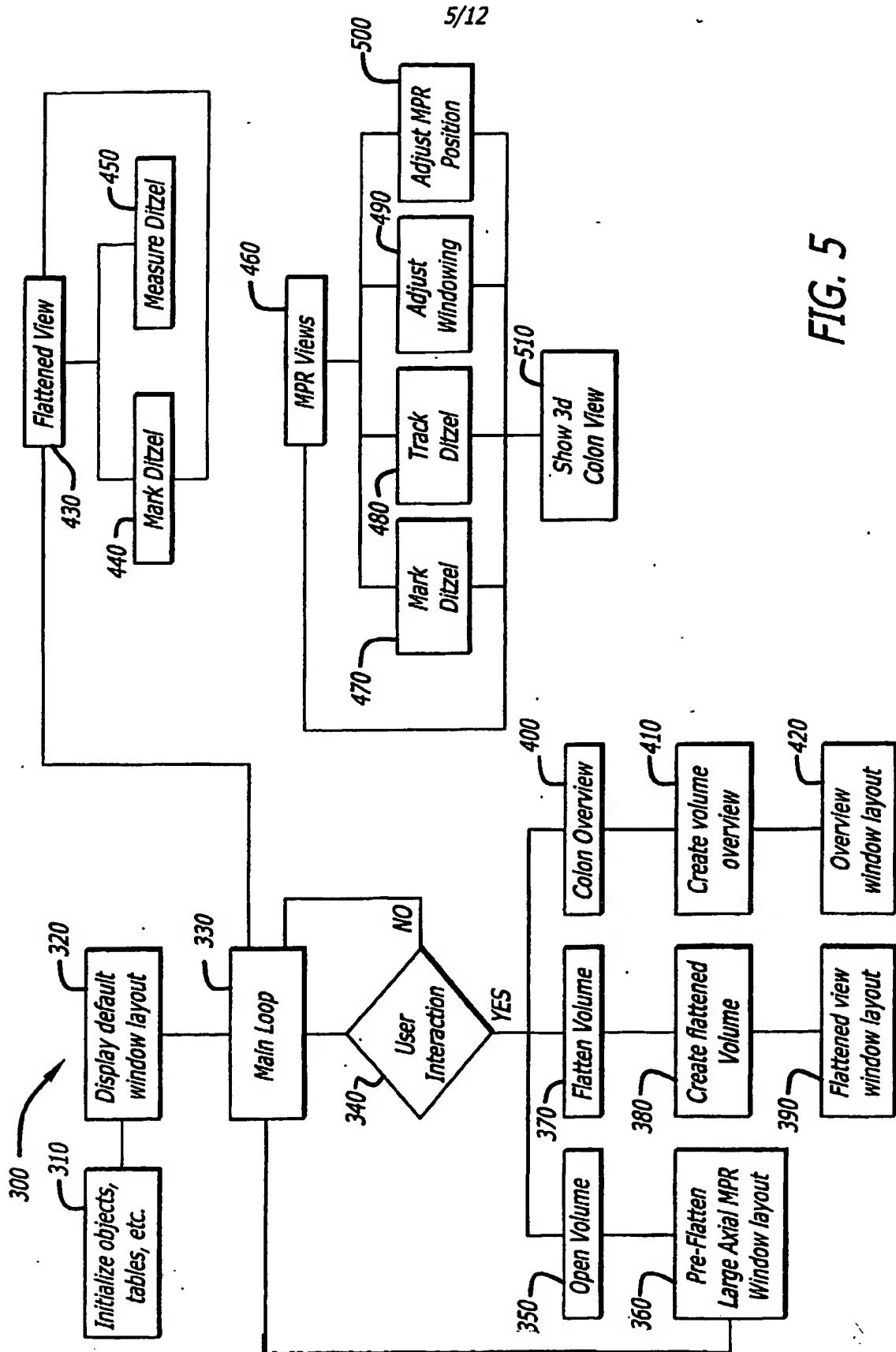

FIG. 5

6/12

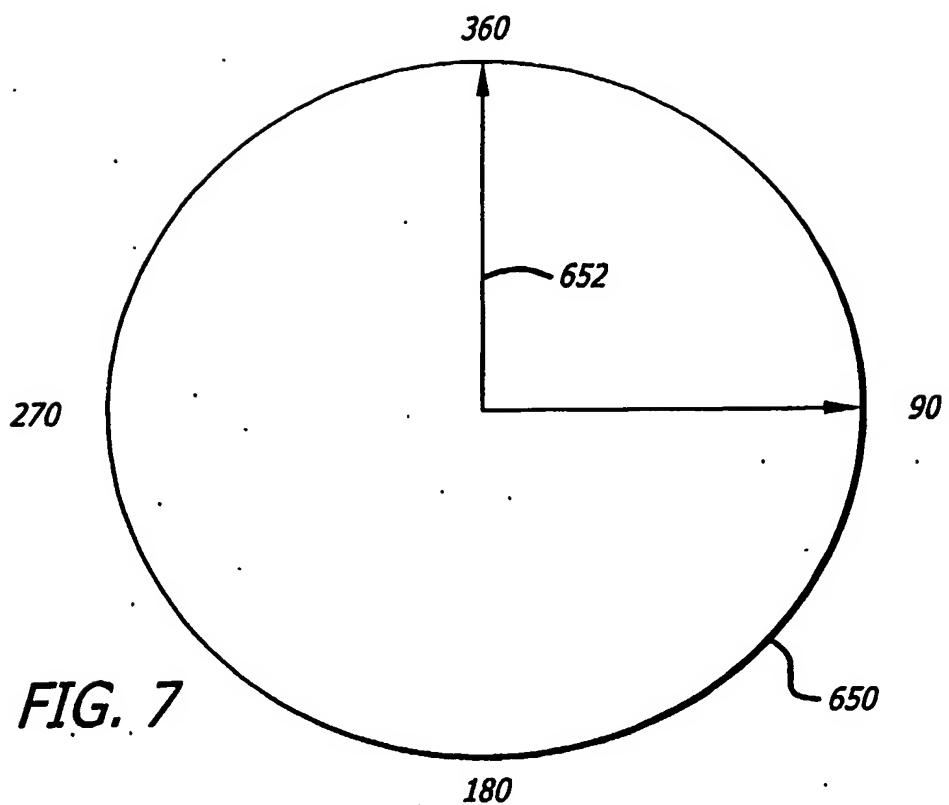

FIG. 7

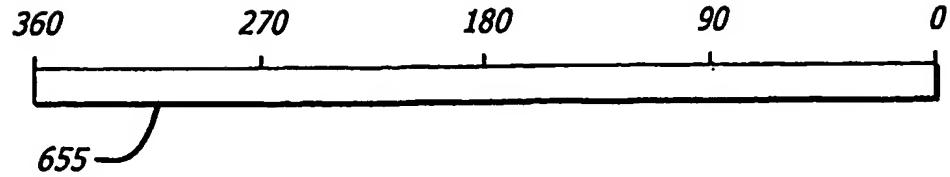

FIG. 8

7/12

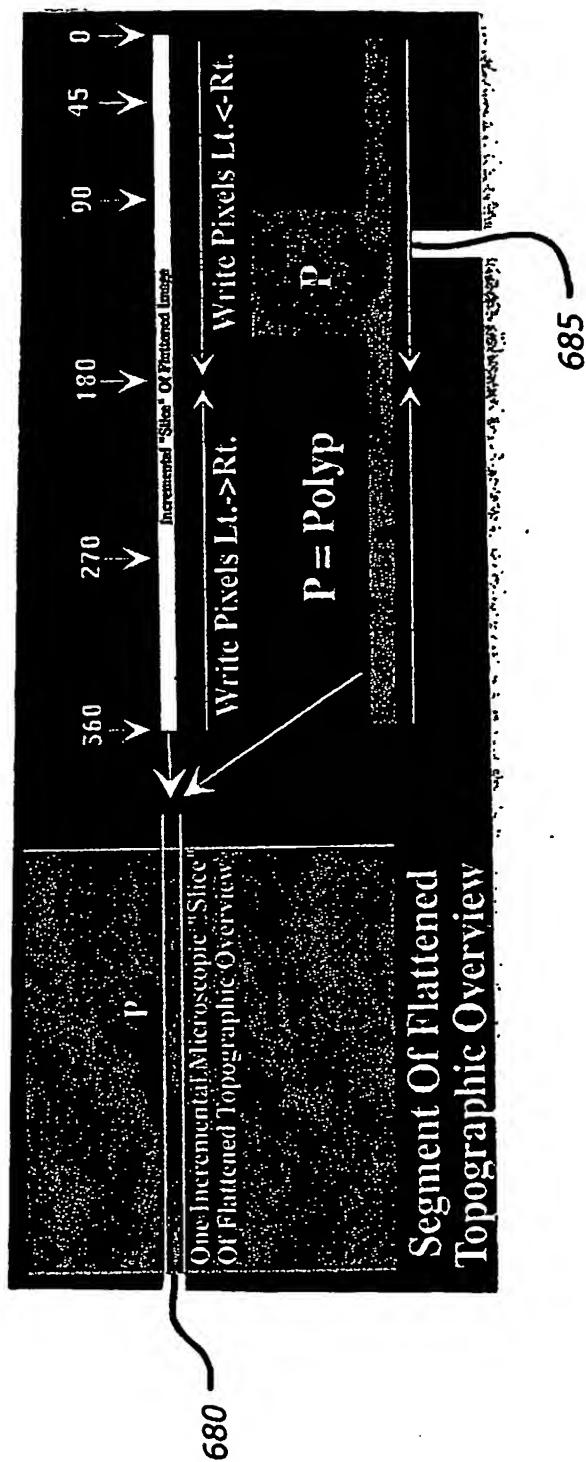

FIG. 9

8/12

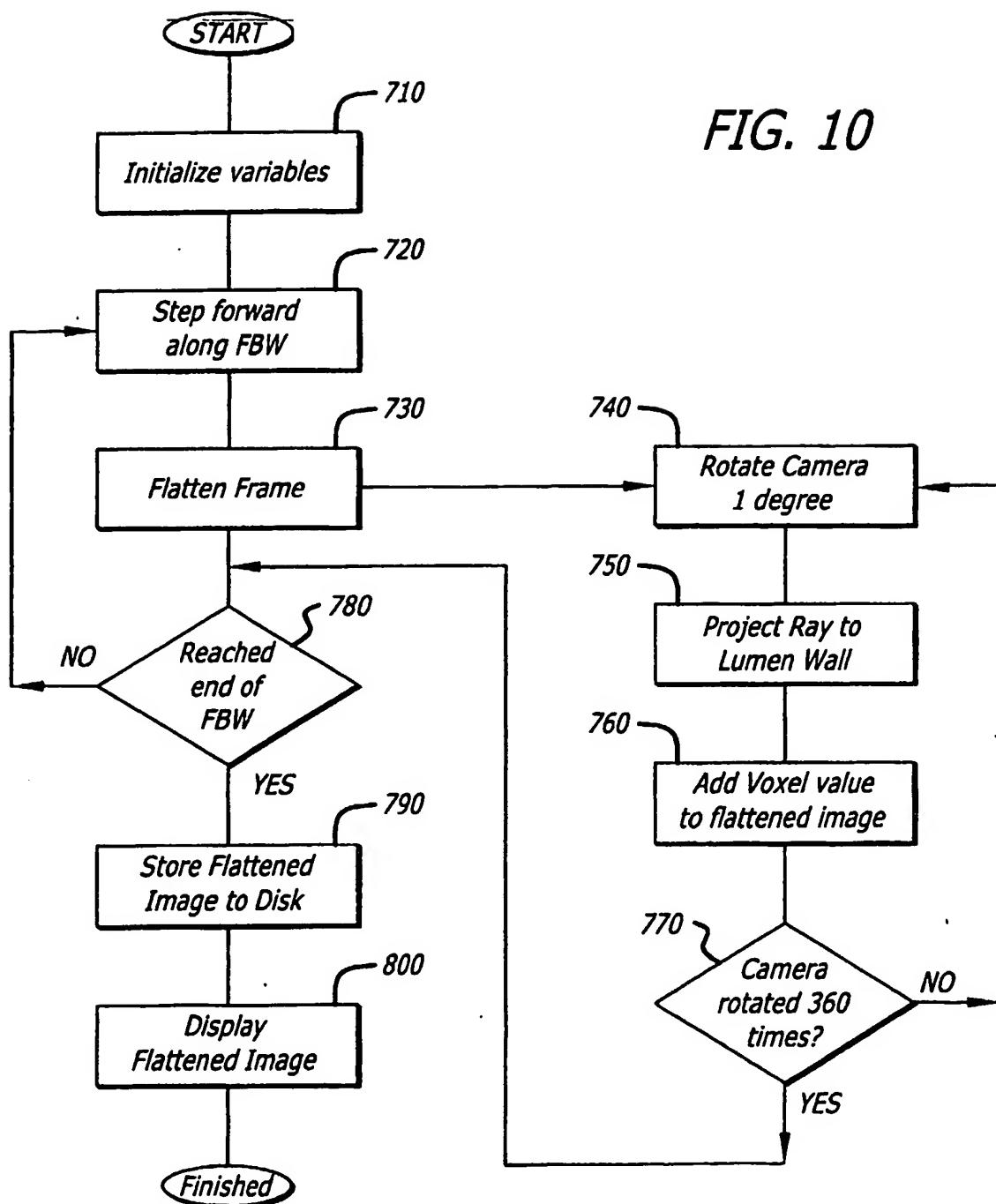

10/15/07 337

PCT/US03/07996

WO 03/077758

9/12



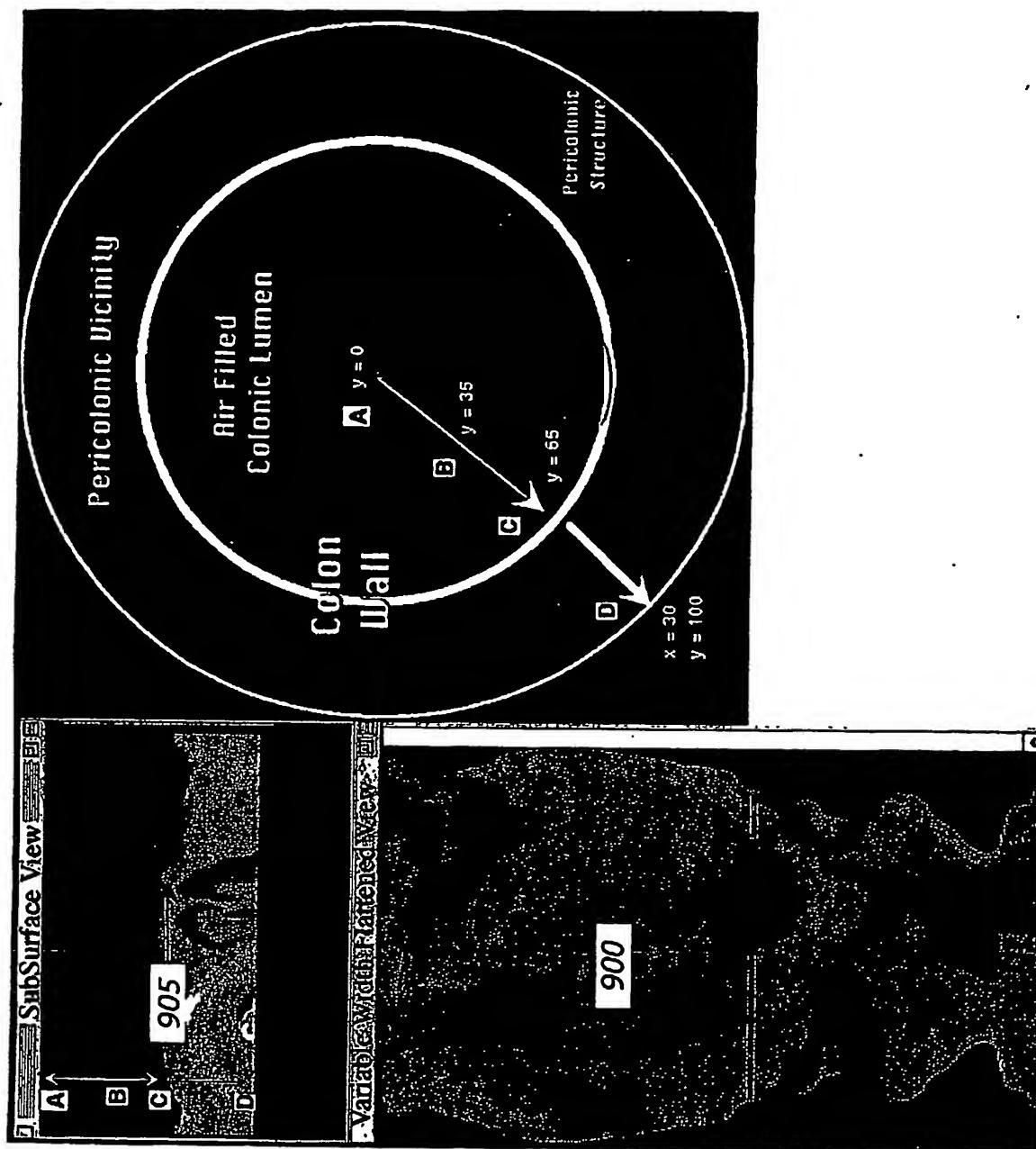

10/12

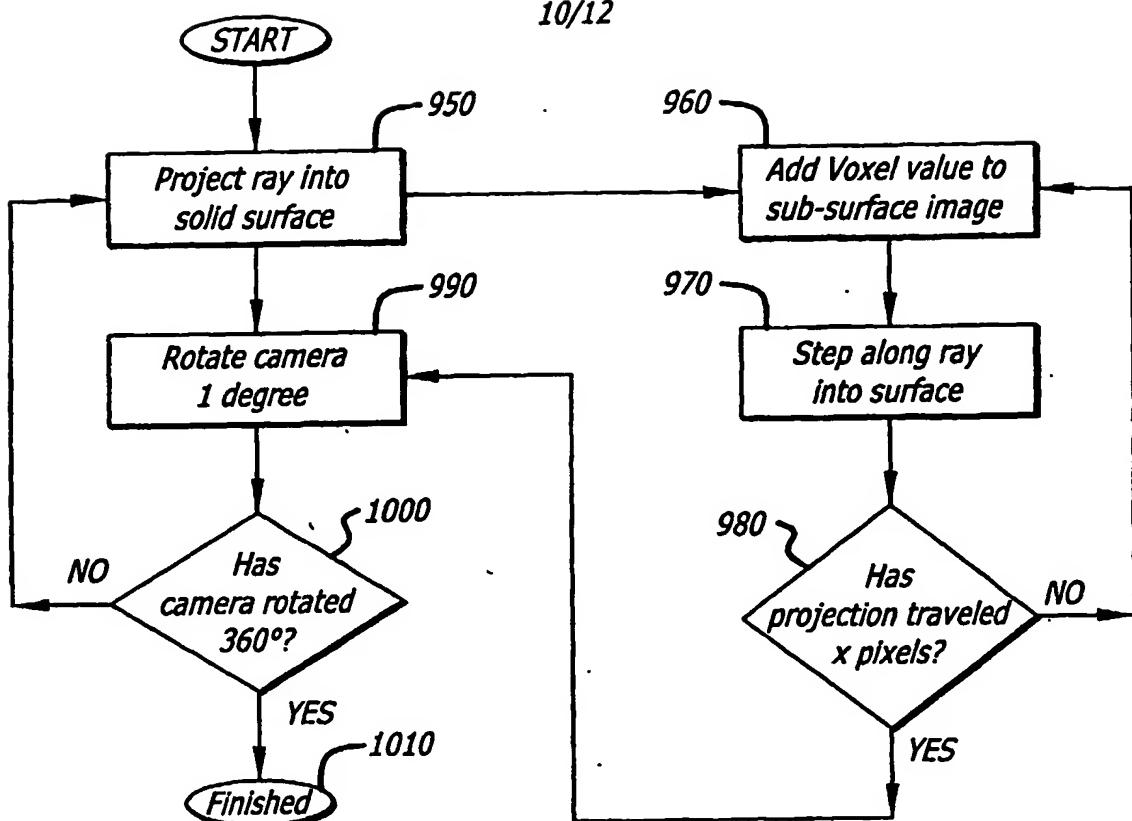

FIG. 12

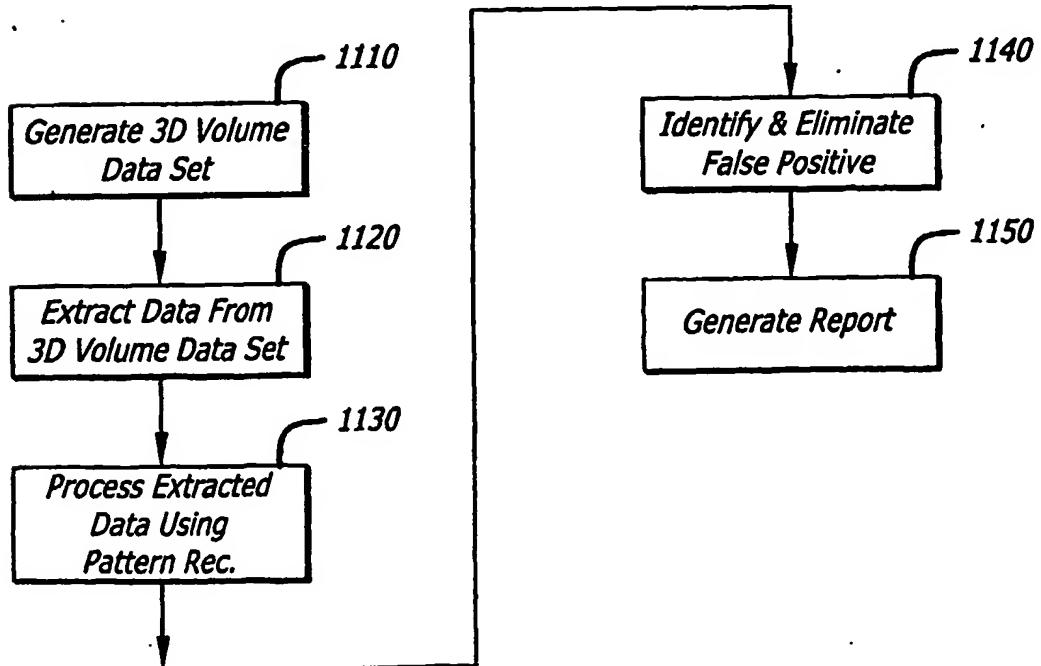

FIG 13

11/12

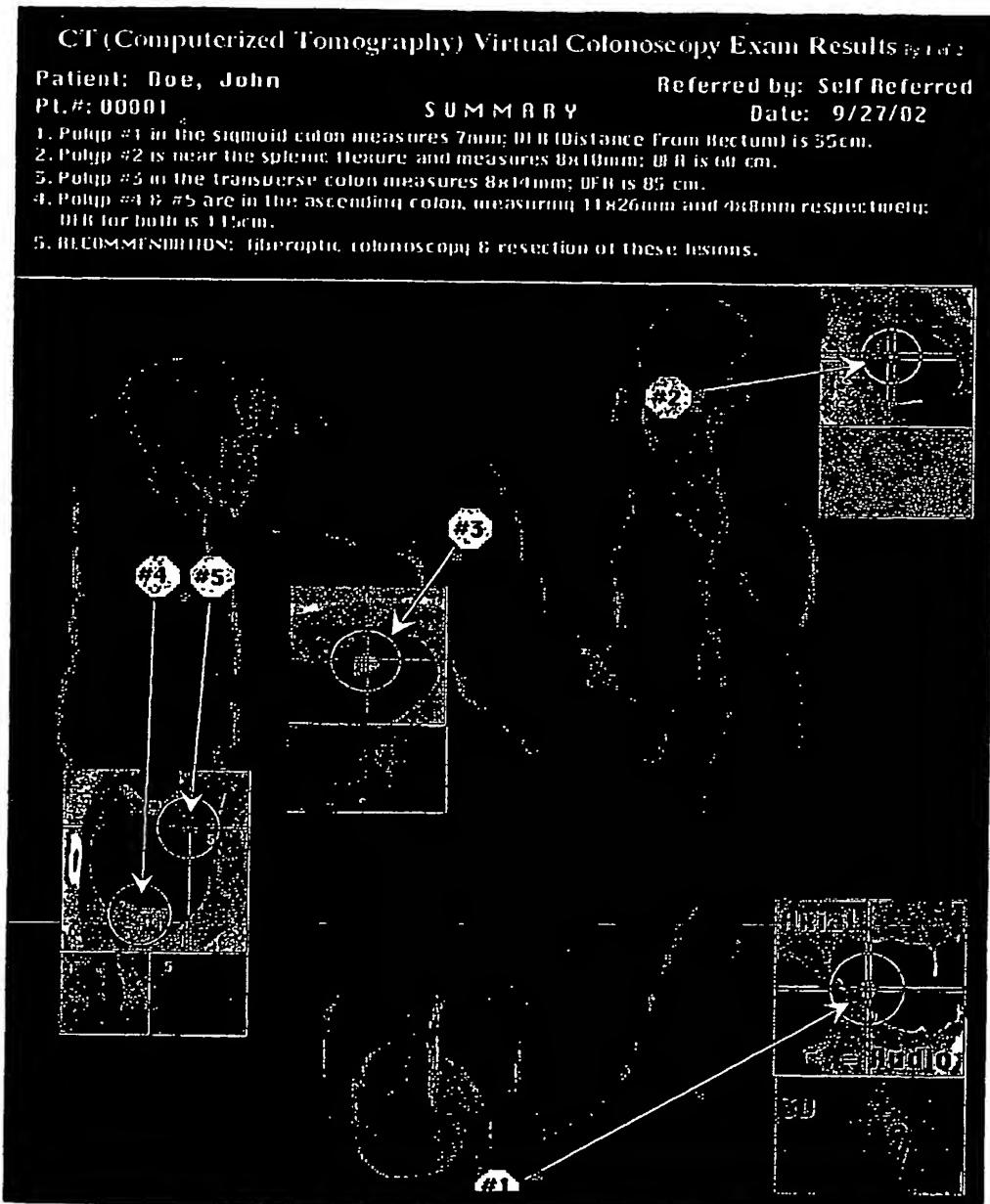

**FIG. 14**

12/12

This Screening Exam Represents A New and Unique Concept In Personal Awareness
CT (Computerized Tomography) "Virtual Colonoscopy" Exam Results Pg. 1 of 2

| | |
|--------------------|----------------------------|
| Patient: Doe, John | Referred by: Self Referred |
| Pt.#: 00001 | SUMMARY |
| | Date: 9/27/02 |

1. Polyp #1 in the sigmoid colon measures 7mm; DFR (Distance From Rectum) is 35cm.
 2. Polyp #2 is near the splenic flexure and measures 8x10mm; DFR is 60 cm.
 3. Polyp #3 in the transverse colon measures 8x14mm; DFR 85cm.
 4. Polyp #4 & #5 are in the ascending colon, measuring 11x26mm and 4x8mm respectively, DFR for both is 115cm.
 5. RECOMMENDATION: fiberoptic colonoscopy & resection of these lesions.

INDICATIONS: Evaluate for possible colonic mass or resectable intraluminal polyp (>6mm).

EXAM: A CT exam of the abdomen and pelvis was performed in the prone and supine positions following insufflation of the colon with room air according to the virtual Colonoscopy scanning protocol. This exam is intended only for screening purposes and a clinical correlation discussion of findings with a personal physician is absolutely necessary.

FINDINGS/COMMENT:

| ① Prep/Inflation FINDINGS | RECTUM | Key Images |
|---------------------------------|--|------------|
| | The lumen is clear of fluid and/or retained fecal material. The rectum/ampulla shows no evidence for polyp or mass. | |
| ② Prep/Inflation FINDINGS | Sigmoid Colon | Ax. #151 |
| | The lumen is clear of fluid and/or retained fecal material. a 7mm diameter polyp is identified approx. 35cm from the rectum. | |
| ③ Prep/Inflation FINDINGS | Descending (Left) Colon & Splenic Flexure | Ax. #63 |
| | The lumen is clear of fluid and/or retained fecal material. An 8mm x 10mm polyp is identified near the splenic flexure approx. 60 cm. from rectum | |
| ④ Prep/Inflation FINDINGS | Transverse Colon & Hepatic Flexure | Ax. #40 |
| | The lumen is clear of fluid and/or retained fecal material. At midtransverse colon there is an 8x14mm pedunculated polyp approx. 85 cm. from rectum. | |
| ⑤ Prep/Inflation FINDINGS | Ascending (Right) Colon | Ax. #50 |
| | The lumen is clear of fluid and/or retained fecal material. Two polyps are identified. Both are approx. 115 cm. from rectum. The larger measures 11x26mm and appears somewhat flat. The smaller (on opposite wall, partially hidden by a haustral fold) measures approx. 4x8mm. | |
| ⑥ Prep/Inflation FINDINGS | Cecum & Iliocecal Valve | |
| | The lumen is clear of fluid and/or retained fecal material. Cecum is unremarkable. Iliocecal valve has a normal appearance | |

You undertook this screening exam to assess your major chest, abdominal and pelvic organs for purposes of excluding obvious structural changes that you should know about. This screening exam DOES NOT and CANNOT evaluate the function of your different organs. We urge you to share this report and the accompanying self launching CD-ROM (containing your images) with your personal physician so that together you may weigh these screening results and decide if any lifestyle or dietary changes....plus additional diagnostic imaging or specialized functional organ specific tests are warranted.

FIG. 15

**This Page is Inserted by IFW Indexing and Scanning
Operations and is not part of the Official Record**

BEST AVAILABLE IMAGES

Defective images within this document are accurate representations of the original documents submitted by the applicant.

Defects in the images include but are not limited to the items checked:

- BLACK BORDERS**
- IMAGE CUT OFF AT TOP, BOTTOM OR SIDES**
- FADED TEXT OR DRAWING**
- BLURRED OR ILLEGIBLE TEXT OR DRAWING**
- SKEWED/SLANTED IMAGES**
- COLOR OR BLACK AND WHITE PHOTOGRAPHS**
- GRAY SCALE DOCUMENTS**
- LINES OR MARKS ON ORIGINAL DOCUMENT**
- REFERENCE(S) OR EXHIBIT(S) SUBMITTED ARE POOR QUALITY**
- OTHER: _____**

IMAGES ARE BEST AVAILABLE COPY.

As rescanning these documents will not correct the image problems checked, please do not report these problems to the IFW Image Problem Mailbox.